**ORIGINAL ARTICLE** 

# SURGICAL OUTCOME OF LUMBAR DEGENERATIVE SPONDYLOLISTHESIS WITH REDUCTION VERSUS FUSION IN SITU.

Aqeel Ahmed Memon'Imtiaz Hashmi'Sohail Rafi ' Idreesshah' Mustufa Perwaiz' 'Department of Orthopaedic, Ziauddin University Hospital

# ABSTRACT

**Background:** Surgical approaches used in the treatment of patients with severe lumbar spondylolisthesis(Grade II and Grade III) are usually associated with a great deal of controversies. The objective of the study was to assess the surgical outcomes of severe Lumbar spondylolisthesis treated with either pedicle screw fixation, reduction and fusion or instrumented Fusion in-situ.

**Methods:** We retrospectively studied 32 patients (20 females and 12males), whohadsevere lumbar spondylolisthesis. All patients were divided in two groups (group Areduction and fusionand group B fusion in-situ). The mean follow-up period was 6 months. Radiological and clinical outcomes were measured by slip percentage, slip angle correction rate, Oswestry Disability index(ODI), visual analogue scale (VAS). Data was analyzed by SPSS version 22.0

**Results:** The analysis of the preoperative visits and final follow-up of all patients indicated that vertebral reduction and fusioncould slightly enhance the surgicaloutcome in comparison to instrumentedfusion in situ. Preoperative and Postoperative data was collected in all patients and found VAS from 7.76 to 2.08 in group-A and VAS from 8.5 preoperative to 2.4 postoperative in group-B and ODI from 69.42% to 20.06 % in group-A and 70.9% to 22% in group-B and mean slipcorrection rate was 59.8 %. There was no single case of loss of reduction.

**Conclusion:** The reduction, fusion and spinal decompression enhances surgical outcome and it can be concluded thatsuch procedure is slightly superior over fusionin situ.Excellent and good levels of satisfaction were observed in all group-A patients, although surgical time was slightly more than fusion in-situ group.

**KEYWORDS:** lumbar vertebrae, Instrumentation, Spinal Fusion

Corresponding Author Aqeel Ahmed Memon Ms. Orthopaedics Postgraduate Student Department of Orthopaedic, Ziauddin University Hospital Email: aqeelahmed1478@gmail.com

## INTRODUCTION

Lumbar degenerative spondylolisthesisis slippage of one lumbar vertebra on the lower one as the result of degenerative changes in spine<sup>1</sup>. Symptomatic patients respond well to non-surgical treatments such as lifestyle modification,NSAIDS,physical therapy,epidural injection<sup>2,3</sup>. Surgical indications include refractory cases with unbearable symptoms, unresponsive to a conservative treatment more than 3 months, rest pain, progressive radicular symptoms and high grade spondylolisthesis and – sagittal imbalance.

A range of surgical techniques has been used for surgical treatment of lumbar degenerative spondylolisthesis. These include in-situ posteriolateral fusion, in situ transsacral fusion, vertebral reduction and fusion via two separate anterior and posterior approaches or a single stage posterior approach are the commonly performed techniques. In operative management ofhigh gradespondylolisthesis, the risk of neurologic complications and pseudoarthrosisis usually high. It would be ideal to find a simple method that can restore normal spinal alignment without causing any iatrogenic complications and can provide satisfactory clinical outcomes. In this study, we aim to evaluate the surgical outcomes of high gradespondylolisthesis treated with either intraoperative distraction rod, vertebral reduction, fusion and instrumentation through the isolated posterior approach or in-situ fusion without reduction.

### **METHODS**

We retrospectively studied the patients with high grade (>50% slippage) lumbar spondylolisthesis that was treated surgically atorthopedic department Dr Ziauddin university hospital Clifton Karachi. The selected patients were operated from sept:2015to sept:2016with average age59.53 years ± 7.87.Those Patients who were unresponsive >3 months to conservative management, with progressive low back pain and radicular symptoms in legs with neurological deficit, radiographically confirmed diagnosis were included in this study and Patients with revision lumbar spine surgery and infection, malignancy,lumbar congenital deformity and follow up period of less than 6 months were excluded from the study.Magnetic resonance imaging scans, antero-posterior and lateral radiographs in standing were taken for all of our patients preoperatively.We measured slip angle formed by the L5inferior endplate and the line perpendicular to the posterior aspect of S1usingMeyerding angle as seen in fig.17and calculated slip percentage of anterior displacement of the upper vertebra on the top of the lower vertebra.<sup>8</sup>After explaining the surgical procedure in local language and English, all patients signed informed consent. All the surgical procedures were performed by a single surgical team and in the same manner. There was not complication seen in all operated patients.

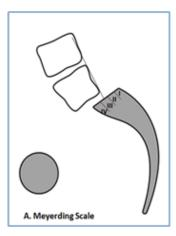

Figure 1: For each one quarter that upper vertebrae is displaced forward on vertebra below Grade 1 – (1-25%) Grade II – ( 25-50%) Grade III – ( 50-75% ) Grade IV – ( more than 75 % )

After the general anesthesia, the patient was placed in proneposition.With midline posterior spinal incision, we performed Transforminal to achieve 360 degree fusion and after that pedicle screw fixation and rod insertion.followed by Decompression and at the time of screw head insertion, depending on the amount of replacement needed, the proximal screwhead placed ahead of the distal screws. Therefore, with tightening of the proximal screws, the slipped vertebra will come back to the original place. To do this, we first tightened both distal screws to the longitudinal rods. Then, we applied mild distracting force between proximal and distal screws to facilitate the reduction maneuver and later we tightened the proximal screws to draw back the slipped vertebra and finally auto genous bone graft was used to achieve fusion and in other group of patient we performed decompression and instrumented in-situ fusion without reduction. Interbody cage was used in all patients.

The patients' pain and disability were assessed by visual analogue scale (VAS) and oswestry disability index(ODI) questionnaire<sup>9,10</sup>.These forms are completed by the patients themselves.Meyerding angle was measured pre and postoperatively on xrays and last follow up visit at 6months. Correction rate was calculated as Slip Correction Rate (%)-(Preoperative - Postoperative slip %)/ preoperative slip% x 100

### **Statistical Analysis**

A descriptive analysis was done for demographic and clinical features and results were presented as mean ± standard deviation for quantitative variables like, age, Oswetry Disability Index (ODI) and Visual Analogue Scale (VAS). For qualitative variables frequencies and percentages were presented like gender, diagnosis grade and surgical procedures. To determine the association between Diagnosis arade and surgical procedure, Chi-square / Fisher's exact test was applied. Just to find out the difference between pre and post-operative VAS and ODI, Paired sample t-test was applied. Statistical analyses were conducted by using the Statistical package for social science SPSS version 22 and all p-values were two sided and considered as statistically significant if < 0.05

## RESULTS

Out of 32 patients(table 1)evaluated in this study, 20 (62.5%) were women and 12 (37.5%) were men with mean age of  $59.53 \pm 7.87$  at surgery. They were followed up for 6 months. All patients are divided in two groups according to surgical procedure (reduction group A and fusion in-situ group B

)Patients with lumbar degenerative spondylolisthesis grade II and grade III were selected(Table 2) for study that included 6 (18.8%) patients with L4 /L5 grade II spondylolisthesis and 18 (56.3%) with L5/S1 grade II, while 5 (15.6%) patients with L4/L5 grade III and 3 (9.4%) patients with L5/S1 grade III spondylolisthesis, Pre and postoperatively VAS and ODI score was compared in both groups i-e VAS from7.76 to 2.08 in group A and VAS from 8.5 to 2.4 in group B and ODI from 69.42% to 20.06% in group-A and 70.9% to 22% in group-B (Table 3). Intra-operatively no complication occurred and similarly post-operatively there was no worsening of neurological symptoms, instead all patients had significant postoperative resolution of symptoms.

There were no significant increases in the complication and mortality rates following surgery in this patient population compared with younger patients

Characteristics	n
Age in years	$59.53 \pm 7.87$
Preoperative VAS (group A)	$7.76\pm0.58$
Postoperative VAS	$2.08\pm0.32$
Preoperative ODI (group A)	$69.42 \pm 3.64$
Postoperative ODI	$20.06 \pm 1.07$
Gender	
Male	12 (37.5 %)
Female	20 (62.5%)
Diagnosis	
L4/L5 Spondylolisthesis Grade II	6 (18.8%)
L5/S1 Spondyolisthesis Grade II	18 (56.3%)
L4/L5 Spondylolisthesis Grade III	5 (15.6%)
L5/S1 Spondylolisthesis Grade III	3 (9.4%)
Procedure	
Reduction	17 (53.1%)
Fusion in Situ	15 (46.9%)

# TABLE 1: FREQUENCY OF FRACTURE SITE IN BOTH STUDY GROUPS

## TABLE 2: REDUCTION AND FUSION IN-SITU PROCEDURES IN DIFFERENT DIAGNOSIS

	Diagnosis				
Paramete r	L4/L5 Spondylolisthesi	L5/S1 Spondyolisthesi	L4/L5 Spondylolisthesi	L5/S1 Spondylolisthesi	<i>p-</i> valu
	s Grade II	s Grade II	s Grade III	s Grade III	e
Procedur					
e					
Reduction	2 (33.3%)	14 (77.8%)	0 (0%)	1 (33.3%)	0.00
Fusion in- Situ	4 (66.7%)	4 (22.2%)	5 (100%)	2 (66.7%)	9
Gender					
Male	4 (66.7%)	6 (33.3%)	1 (20.1%)	1 (33.3%)	0.39
Female	2 (33.3%)	12 (66.7%)	4 (79.9%)	2 (66.7%))	4

Group A					
Parameters	Preoperative	Postoperative	p - value		
VAS	$7.76 \pm 0.58$	$2.08\pm0.32$	< 0.001		
ODI	69.42 % ± 3.64	$20.06\% \pm 1.07$	< 0.001		
Group B					
<b>D</b> (		Postoperative			
Parameters	Preoperative		p - value		
VAS	$8.5 \pm 0.72$	$2.4 \pm 0.2$	< 0.002		
ODI	$70.9\% \pm 2.21$	22 % ± 2.1	< 0.002		

# TABLE 3: A COMPARISON OF PREOPERATIVE AND POSTOPERATIVE VAS AND ODI SCORE IN REDUCTION AND FUSION IN SITU GROUPS

## DISCUSSION

For High grade spondylolisthesis, various approaches (posterior only, staged or simultaneous anterior and posterior approaches) have been reported in the literature, but it would be ideal to identify a posterior spinal approach that can achieve all our surgical aims and provide appropriate long-term results<sup>11,12</sup>.In High grade (II and III)spondylolisthesis, there is controversy about vertebral reduction or in-situ fusion among spine surgeons. It seems that due to the availability of more powerful and smaller implants that are more likely to achieve a successful fusion and provide better clinical satisfaction, hence, reduction seems to be more popular<sup>13</sup>. Therefore, a variety of reduction techniques have been invented by numerous authors. Many of them have raised the issue of aradual reduction of the slipped vertebra<sup>14,15</sup>. Karampalisetal (14) used Magerl's externalfixator for this purpose and performed circumferential fusion in 9 patients with high grade spondylolisthesis and measured both clinical and radiological outcomes after about 11 years. The improvement in slip magnitude (Meyerding classification), slip angle, lumbosacral angle, sacral rotation, and sacral inclination were 2.9 grades,66%, 47%, 51%, and 47%, respectively.Solid fusion was achieved in 88.9% of the patients. Mean postoperative ODI and low back outcome scores were 8%

and 56.6%, respectively. The author finally recommended this technique as a powerful and safe technique without any neurologic complications that may be associated with other procedures. In comparison, the number of patients in this study was more than twice and none of the patient had any surgical complications. Postoperative ODI in our study was20.06 % in reduction group and 22% in fusion in-situ group.

this study was a retrospective which inevitably has some inherent limitations. The number of patients was not significantly large, and no CT scan was done for accurate assessment of fusion. In future, a larger prospective studies ARE required using similar technique to confirm the results of this study.

# CONCLUSION

Insurgical treatment of severe lumbar spondylolisthesis, the use of a distraction rod and pedicle screws to reduce the slipped vertebra in combination with spinal decompression, posterolateral fusionis associated with satisfactory clinical and radiological outcomes which is slightly better than fusion in-situ and this method can be the method of choice in grade II and grade III lumbar spondylolisthes

# REFERENCES

1. Hu SS, Tribus CB, Diab M, GhanayemAJ.Spondylolisthesis and spondylolysis.J Bone Joint Surg Am. 2008; 90:656 –71

2. Kalichman L, Hunter DJ. Diagnosis and conservative management of degenerative lumbar spondylolisthesis. Eur Spine J. 2008; 17:327 –35. Doi: 10.1007/s00586-007-0543-3.

3. Sengupta DK, Herkowitz HN. Lumbar spinal stenosis. Treatment strategies and indications for surgery. Orthop Clin North Am. 2003; 34:281–95.

4. Sengupta DK, Herkowitz HN. Degenerative spondylolisthesis: review of current trends and controversies. Spine(PhilaPa1976)2005;30:71–81. Doi: 10.1097/01.brs.0000155579.88537.8

5. Issack PS, Cunningham ME, Pumberger M, Hughes AP, Cammisa FP. Jr. Degenerative lumbar spinal stenosis: evaluation and management. J Am Acad Orthop Surg. 2012; 20:527 –35. Doi: 10.5435/-JAAOS-20-08-527.

6. Omidi-Kashani, Farzad, AlirezaHootkani, LidaJarahi, ManizhehRezvan and Amir Moayedpour. "Radiologic and Clinical Outcomes of Surgery in High Grade Spondylolisthesis Treated with Temporary Distraction Rod." Clinics in orthopedic surgery 2015.

7. Meyerding HW. Spondylolisthesis: surgical fusion of lumbosacral portion of spinal column and interarticular facets: use of autogenous bone grafts for relief of disabling backache. J Int Coll Surg. 1956;26:566–591.

8. Klockner C, Weber U. Correction of lumbosacral kyphosis in high grade spondylolisthesis and spondyloptosis. Orthopade. 2001;30(12):983–987.

9. Wewers ME, Lowe NK. A critical review of visual analogue scales in the measurement of clinical phenomena. Res Nurs Health. 1990; 13 (4):227–236.

10. Fairbank JC, Pynsent PB. The Oswestry Disability Index. Spine (Phila Pa 1976) 2000; 25(22):2940–2952. 11. Kasliwal MK, Smith JS, Kanter A, et al. Management of high-grade spondylolisthesis. Neuro surg Clin N Am. 2013;24(2):275–291

12. Bridwell KH. Surgical treatment of high-grade spondylolisthesis. Neuro surg Clin N Am. 2006;17(3):331–338.

13. Hu SS, Tribus CB, Diab M, Ghanayem AJ. Spondylolisthesis and spondylolysis. J Bone Joint Surg Am. 2008;90(3):656–671

14. Karampalis C, Grevitt M, Shafafy M, Webb J. High-grade spondylolisthesis: gradual reduction using Magerl's external fixator followed by circumferential fusion technique and long-term results. Eur Spine J. 2012; 21:200–206.

15. Wild A, Jager M, Webb JK. Staged reposition and fusion with external fixator in spondyloptosis. Z Orthop IhreGrenzgeb. 2001;139(2):152–156

16. Hyeun Sung Kim, Ravish Patel, ByapakPaudel, Jee-Soo Jang, II-Tae Jang, Seong-Hoon Oh, Jae Eun Park, Sol Lee. Early Outcomes of Endoscopic Contralateral Foraminal and Lateral Recess Decompression via an Interlaminar Approach in Patients with Unilateral Radiculopathy from Unilateral Foraminal Stenosis.World of Neurosurgery; 2017:763-773

17. Kan Liu, Wei Sun, Qiang Lu, Jiying Chen, Jiaguang Tang. A cost-utility analysis of Dynesys dynamic stabilization versus instrumented fusion for the treatment of degenerative lumbar spine diseases. Journal of Orthopaedic Science; 2017:982-987.

18. Jeffrey M. Hills, AhilanSivaganesan, Silky Chotai, Clinton J. Devin. Outcomes and value in spine surgery operative Techniques in Orthopaedics. 2017.Doi.org/10.1053/j.oto.2017.09.002

19. Erik Y. Tye, Joseph E. Tanenbaum, Andrea S. Alonso, Roy Xiao, Michael P. Steinmetz, Thoma E. Mroz, Jason W. Savage. Circum ferential fusion: a comparative analysis between Anterior lumbar interbody fusion with posterior pedicle screw fixation and transforamin a lumbar inter body fusion for L5–S1 isthmic spondylolisthesis. The Spine Journal.2017.Doi.org/10.1016/j.spinee.2017.08.227

20. uoxinFan, GuangfeiGu, YanjieZhu, XiaofeiGuan, AnnanHu, XinboWu, HailongZhang, ShishengHe. Minimally Invasive Transforaminal Lumbar Interbody Fusion for Isthmic Spondylolisthesis: In Situ Versus Reduction. World Neurosurg. 2016 ;90:580-587. Doi:10.1016/j.wneu.2016.02.033..

21. Carol A.Mancuso, M.C.Reid, RolandDuculan, Federico P.Girardi. Improvement in After Lumbar Spine Surgery. The Clinical Journal of Pain .2017:2, 93-98

22. Elliott Kim, Silky Chotai, David Stonko, Joseph Wick, Alex Sielatycki, Clinton J. Devin. A retrospective review comparing two-year patient-reported outcomes, costs, and healthcare resource utilization for TLIF vs. PLF for single-level degenerative spondylolisthesis. European Spine Journal. 2017

23. J. AlexSielatycki, SilkyChotai, DavidStonko, JosephWick, HarrisonKay, Matthew J. McGirt, Clinton J.Devin. Is obesity associated with worse patient-reported outcomes following lumbar surgery for degenerative conditions? Eur Spine J .2016; 25:1627-1633. Doi.org/10.1007/s00586-016-4460-1

24. Khan NR, Clark AJ, Lee SL, Venable GT, Rossi NB, Foley KT. Surgical Outcomes for Minimally Invasive vs Open Transforaminal Lumbar Interbody Fusion: An Updated Systematic Review and Meta-analysis. Neurosurgery. 2015;77(6):847-874. DOI: 10.1227/ NEU.00000000000913

25. Christopher K. Kepler, Alan S. Hilibrand, Amir Sayadipour, John D. Koerner, Jeffrey A. Rihn,Kristen E. Radcliff, Alexander R. Vaccaro, Todd J. Albert, D. Greg Anderson. Clinical and radiographic degenerative spondylolisthesis (CARDS) classification. The Spine Journal. 2015; 15 : 1804-1811 . Doi.org/10.1016/j.spinee.2014.03.045

26. Freyr Gauti Sigmundsson. Determinants of outcome in lumbar spinal stenosis surgery. 2014:1-45 27 .Aoki Y, Yamagata M, Ikeda Y, Nakajima F, Ohtori S, Nakagawa K, Nakajima A, Toyone T, OritaS, Takahashi K. A prospective randomized controlled study comparing transforaminal lumbarinterbody fusion techniques for degenerative spondylolisthesis: unilateral pedicle screw and 1 cage versus bilateral pedicle screws and 2 cages.. J Neurosurg Spine. 2012; (2):153-9. Doi: 10.3171/2012.5.SPINE111044. 28. Hu XQ, Wu XL, Xu C, Zheng XH, Jin YL, Wu LJ, Wang XY, Xu HZ, Tian NF. A systematic reviewand meta-analysis of unilateral versus bilateral pedicle screw fixation in transforaminallumbarinterbody fusion. PloS one. 2014. Doi.org/10.1371/journal.pone.0087501.